# Infection with koi herpesvirus-Disease Card<sup>1</sup>

by

Mark Crane<sup>2</sup>, Motohiko Sano<sup>3</sup> and Cedric Komar<sup>4</sup>

# **Pathogen Information**

- 1. Causative Agent
  - 1.1. Pathogen Type

DNA herpes-like virus

1.2. Disease Name and Synonyms

Infection with koi herpesvirus

Carp nephritis and gill necrosis

Koi mass mortality

1.3. Pathogen Common Name and Synonyms

Koi herpesvirus (KHV)

Carp nephritis and gill necrosis virus (CNGV)

1.4. Taxonomic Affiliation

Unclassified

1.5. Description of the Pathogen

The aetiologic agent was first isolated by Hedrick et al. (2000) and, based on ultrastructure, was named koi herpesvirus. Subsequently, following further disease outbreaks in Israel, it has been suggested that the virus should be named carp nephritis and gill necrosis virus (CNGV) (Ronen et al., 2003). At the International Workshop on koi Herpesvirus, London, February 2004 (Anon., 2004a), it was agreed that these names refer to the same agent as well as the causative agent of the mass mortality of koi and carp reported in the Asian region (Anon., 2004; c.f. Way et al., 2004).

1.6. Authority

In 1997 and 1998, mass mortalities, associated with the presence of a herpeslike virus, occurred in koi carp from several countries including, Germany, UK, the Netherlands, Israel and USA (Bretzinger et al., 1999). The virus was first isolated in cultures of KF-1 cell line (Hedrick et al., 2000). Samples were taken

<sup>&</sup>lt;sup>1</sup> M.Crane, M.Sano and C.Komar (2004). Infection with koi herpes virus - disease card. Developed to support the NACA/FAO/OIE regional quarterly aquatic animal disease (QAAD) reporting system in the Asia-Pacific. NACA, Bangkok, Thailand. 11 pp.

<sup>&</sup>lt;sup>2</sup> Project Leader, AAHL Fish Diseases Laboratory, Australian Animal Health Laboratory (AAHL)

CSIRO Livestock Industries, Private Bag 24, Geelong Vic 3220, Australia, mark.crane@csiro.au

<sup>&</sup>lt;sup>3</sup> Chief, Diagnosis and Training Center, Aquatic Animal Health Division, National Research Institute of Aquaculture, Hiruta 224-1, Tamaki, Watarai, Mie 519-0423, Japan, sanogen@fra.affrc.go.jp

<sup>&</sup>lt;sup>4</sup> Technical Officer, Aquatic Animal Health Asia-Pacific Region, Intervet Norbio Singapore Pte.Ltd, 1 Perahu Road, Singapore 718847, cedric.komar@intervet.com

from adult koi (*Cyprinus carpio*) that were maintained in ponds or tanks in the USA and Israel and were suffering mass mortalities.

1.7. Pathogen Environment

Freshwater

- 2. Modes of Transmission
  - 2.1. Routes of Transmission

Horizontal

2.2. Life Cycle

The origin of the virus is not fully understood. However, it is proven that the infection is transmitted horizontally from other infected fish, such as introduced carriers of infection (Bercovier et al., 2004).

2.3. Associated Factors

The disease is highly contagious and cumulative mortality can approach 100%. Temperature is an important factor. Moving infected fish from 13<sup>o</sup>C to 23<sup>o</sup>C results in rapid onset of mortality (Gilad et al., 2003). In addition, secondary gill infections (for example, *Flavobacterium columnare* and *Aeromonas* spp.) are often associated with KHV infection.

2.4. Additional Comments

Table 1 summarises the sensitivity of the virus to various physico-chemical conditions. Further research is required in this area.

# Table 1. Summary of viral sensitivity to physico-chemical conditions

RESISTANCE TO PHYSICAL AND CHEMICAL ACTION		
Temperature	Infectivity destroyed after 2 days at 35 <sup>o</sup> C (Neukirch, 2003). As a guideline, until further research is undertaken, 60 <sup>o</sup> C for 30 minutes for virus inactivation.	
рН	Infectivity destroyed at pH <3 or >11 (Neukirch, 2003)	
Chemicals	Sensitive to chloroform (and presumably to other lipid solvents and oxidising agents – research required for confirmation)	
Disinfection	As a guideline, until further research is undertaken, disinfection should be carried out as recommended by the OIE (2003).	
Survival	Virus can survive for at least 20 hours in water and probably longer in mud ponds – further research required.	

- 3. Host Range
  - 3.1. Host Type

Common and koi carp

3.2. Host Scientific Names

Cyprinus carpio

### 3.3. Other Known or Suspected Hosts

None

#### 3.4. Affected Life Stage

All age classes; the disease has occurred in fingerling, juvenile and adult common and koi carp.

#### 3.5. Additional Comments

Japanese researchers, during an outbreak in the spring of 2004, recorded that the outbreak occurred in wild carp populations at water temperatures >15-16<sup>o</sup>C, and most of the dead fish were adult. In the field, it appears that adult carp are more susceptible than juveniles.

Permissive temperature range: up to  $28^{\circ}$ C. While the virus may survive at low temperatures (5°C), the temperature range for disease outbreaks appears to be 17-28°C.

Mortality due to infection of other freshwater fish species, such as goldfish (*Carassius auratus*), grass carp (*Ctenopharyngodon idellus*), silver carp (*Hypophthalmichthys molitrix*), silver perch (*Bidyanus bidyanus*) and tilapia (*Oreochromis niloticus*), by this virus has not been observed naturally or by experimental infection (Perelberg et al., 2003). To date, the disease is species specific.

- 4. Geographic Distribution
  - 4.1. Region

The disease and agent have been reported from North America, Asia, Europe, Africa and the Middle East.

4.2. Country

In USA, the virus was first isolated in 1997/8 (Hedrick at al., 2000). Outbreaks of disease with signs similar to infection with KHV were first reported from UK in 1998 with virus isolated in 2000. In Israel, KHV was first diagnosed in 1998 and reported in 1999 (Ariav et al., 1999). The current known geographical range of the disease is shown in table 2.

Europe	America	Asia	Africa
United Kingdom (1998)	USA (1998)	Israel (1998)	S. Africa (2003)
Belgium (1999)		Indonesia (2002)	
Denmark (2002)		China (2002)	
Germany (2002)		Taipei China (2002)	
The Netherlands (2002)		Japan (2003)	
Switzerland (2003)			
Luxemburg (2003)			
Italy (2003)			
Austria (2003)			
France (2003)			

## Table 2. List of countries and dates of first reports of KHV

## 4.3. Additional Comments

It is suspected that, due to the worldwide volume of the ornamental fish trade, the actual geographical range is wider than the known geographical range. The distribution is not, yet, worldwide but covers a wide range of continents.

# **Disease Information**

- 1. Clinical Signs and Case Description
  - 1.1. Host Tissues and Infected Organs

Lesions are observed in, and virus can be isolated from, gill tissue, fresh kidney, liver and spleen indicating that the infection is systemic.

- 1.2. Gross Observations and Macroscopic Lesions
  - Pale/irregular coloration of the gills and skin
  - Severe gill necrosis
  - Superficial branchial and skin haemorrhages
  - Occasionally sunken eyes and congestion of fins are observed

Examples of signs of disease are shown in figures 1 and 2.

#### 1.3. Microscopic Lesions and Tissue Abnormality

- By light microscopy, hyperplasia and fusion of secondary gill lamellae are observed (figure 3). Intranuclear inclusions in the branchial epithelium may be observed. Necrosis of liver, spleen and kidney parenchymal cells can be observed.
- By electron microscopy, intranuclear inclusions containing herpes-like viral particles are observed. (N.B. In the cases in Taiwan (Tu et al., 2004) and Japan, the intranuclear inclusions were rarely found).
- 1.4. OIE Status
  - Infection with KHV is not listed by the OIE
- 2. Social and Economic Significance

*Cyprinus carpio* is raised as a foodfish (common carp) in many countries and ornamental varieties (koi) are popular as pets with hobbyists and as exhibition fish. The value of individual ornamental koi can be as high as US\$several thousand. Production of carp aquaculture worldwide is valued at US\$several billion per annum.

3. Zoonotic Importance

To date, no zoonotic reports exist.

4. Diagnostic Methods

Different diagnostic procedures exist but, to date, an agreed standard diagnostic procedure has not been developed. Currently, several methods are in the process of being ring-tested among laboratories specialised in KHV diagnosis. Following this evaluation, it is anticipated that a recommended standard diagnostic procedure will be established.

## 4.1. Screening Methods

Detection of carriers is a major issue. For quarantine, participants at the International koi Herpesvirus Workshop, London, 12-13 Feb. 2004 (Anon., 2004a) recommended that rearing fish at 23-28<sup>o</sup>C for a minimum of 2 weeks (3-4 weeks would be better) followed by PCR check for KHV can be useful for detection of carrier fish. The procedure should be performed at the time of both exporting and importing.

This principle is used for the testing of koi carp before exhibitions: Due to the highly contagious nature of the disease co-habitation can be used to determine whether very expensive koi carp are infected. Since koi carp are very expensive lethal sampling is not appropriate. Thus prior to importation of koi carp the koi are placed in quarantine tanks together with (cheaper) common carp that were demonstrated free of KHV. After 2 weeks at 23-28<sup>o</sup>C, the common carp are sacrificed and tested for KHV. If these fish are free from the disease, then the more expensive koi are considered free as well.

4.1.1. Level I

There are no diagnostic signs exhibited by sub-clinical carriers.

4.1.2. Level II

Histopathological lesions in sub-clinical carriers are not detectable.

4.1.3. Level III

Virus isolation in cell culture does not appear to be reliable. Detection of carriers by PCR may be more reliable than virus isolation but is subject to well-established caveats.

4.2. Presumptive Methods

4.2.1. Level I

Disorientation, erratic swimming behaviour, mass mortality, discoloration and severe necrosis of the gills are indicative of infection with KHV.

4.2.2. Level II

By light microscopy, hyperplasia and fusion of secondary gill lamellae are observed. Intranuclear inclusions in the branchial epithelium may be observed. Necrosis of liver, spleen and kidney parenchymal cells can be observed.

4.2.3. Level III

By electron microscopy, intranuclear inclusions containing herpes-like viral particles are observed. (N.B. In the cases from Taiwan (Tu et al., 2004) and Japan, intranuclear inclusions were rarely found).

## 4.3. Confirmatory Methods

4.3.1. Level I

There are no pathognomonic signs of infection with KHV.

4.3.2. Level II

Differentiation from *Herpesvirus cyprini* (Carp herpesvirus 1 (CHV)) and other gill diseases responsible for gill necrosis such as *Flavobacterium columnare* infection is required.

## 4.3.3. Level III

#### 4.3.3.1. Virus Isolation

For virus isolation, gill tissue, fresh kidney and spleen from acutely infected or moribund animals should be sampled. However, it should be noted that once gill tissue has been infected by KHV it becomes necrotic and very often develops secondary bacterial infections (for example, *Flavobacterium columnare* or *Aeromonas* spp.). Therefore it is more difficult to isolate virus from necrotic gill tissue and the cell culture medium becomes contaminated by bacteria even with the use of antibiotics. Therefore, it may be preferable to isolate this virus from internal organs and especially kidney. Virus isolation, using fresh tissues from moribund fish, can be achieved using KF-1 (or common carp brain (CCB)) cell cultures (Hedrick et al. 2000; Neukirch & Kunz, 2001). Virus isolation from frozen tissues can be unreliable. This method is not suitable for detection of carriers. Even using moribund or freshly dead fish, virus isolation can sometimes fail (because of low susceptibility of the cells).

#### 4.3.3.2. Nucleic Acid Assay

Currently, any one of several available polymerase chain reaction (PCR) assays can be used (Gilad et al., 2002; Gray et al., 2002; Bercovier et al., 2004). For PCR, fresh or frozen gill tissue, kidney and spleen from moribund or freshly dead fish. In addition, histopathology in conjunction with *in situ* hybridization with specific probe is useful (Way et al., 2004).

#### 4.3.3.3. Immunoassays

ELISA for detecting anti-KHV carp antibody is available for screening exposed fish (Ronen et al., 2003).

5. Control Methods

As with other viral infections, no treatment is possible. In addition, while research on a vaccine is on-going (Ronen et al., 2003), no commercial vaccine is, as yet, available.

For facilities that are affected or are suspected of being affected, the following control measures, where practical, are recommended:

- Restrictions on movements and transportation of fish
- Sanitary slaughtering of affected and suspected fish
- To eliminate contaminated pond water as a source of infection, treat water with chlorine prior to draining (OIE, 2003)
- Restriction of water movements onto and off farms
- For quarantine measures applied to movement of potential carriers see section 4.1.
- Due to the highly contagious nature of this disease, early detection is critical. Where practical, emergency harvest of food fish that remain fit for human consumption should be considered.

### **Selected references**

- Anon. 2004. Electronic Newsletter, Fish Health Section/Asian Fisheries Society Issue No. 3, January/February 2004, pp. 1-3.
- Anon. 2004a. The International Koi Herpesvirus Workshop, London, 12-13 February 2004 (http://www.frmltd.com/Workshop\_KHV.htm)
- Ariav, R; Tinman, S; Bejerano, I. 1999. First report of newly emerging viral disease of *Cyprinus carpio* species in Israel. *EAFP* 9<sup>th</sup> Int. Conf., 19-24 September 1999, *Rhodes. Book of Abstracts*, P-151.
- Bercovier, H; Eldar, A; Alotkin, A; Eldar, A. 2004. KHV and possible existence of a carrier state. International Koi Herpesvirus Workshop, London, 12-13 February 2004. http://www.frmltd.com/Workshop\_KHV.htm
- Bretzinger, A; Fischer-Scherl, T; Oumouna, M; Hoffmann, R; Truyen, U. 1999. Mass mortalities in koi carp, *Cyprinus carpio*, associated with gill and skin disease. *Bull. Eur. Assoc. Fish Pathol.* 19: 182-185.
- Gilad, O; Yun, S; Andree, KB; Adkison, MA; Way, K; Willits, NH; Bercovier, H; Hedrick, RP. 2003. Molecular comparison of isolates of an emerging fish pathogen, koi herpesvirus, and the effect of water temperature on mortality of experimentally infected koi. *J. Gen. Virol.* 84: 2661-2668.
- Gilad, O; Yun, S; Andree, KB; Adkison, MA; Zlotkin, A; Bercovier, H; Eldar, A; Hedrick, RP. 2002. Initial characteristics of koi herpesvirus and development of a polymerase chain reaction assay to detect the virus in koi, *Cyprinus carpio koi*. *Dis. Aquat. Org.* 48: 101-108.
- Gray, WL: Mullis, L; LaPatra, SE; Groff JM; Goodwin A. 2002. Detection of koi herpesvirus DNA in tissues of infected fish. *J. Fish Dis.* 25: 171-178.
- Hedrick, RP; Gilad, O; Yun, S; Spangenberg, JV; Marty, GD; Nordhausen, RW; Kebus, MJ; Bercovier, H; Eldar, A. 2000. A Herpesvirus Associated with Mass Mortality of Juvenile and Adult Koi, a Strain of Common Carp. J. Aquat. An. Hlth. 12: 44-57.
- Neukirch, M. 2003. Effect of different temperatures and pH values on the infectivity of viruses isolated from Koi. In: EAFP 11<sup>th</sup> Int. Conf., Malta, 21-26th September 2003. Abstr. P-80.
- Neukirch, M; Kunz, U. 2001. Isolation and preliminary characterization of several viruses from koi (*Cyprinus carpio*) suffering gill necrosis and mortality. *Bull. Eur. Ass. Fish Pathol.* 21: 125-135.
- OIE. 2003. Methods for disinfection of aquaculture establishments. In: Manual of Diagnostic Tests for Aquatic Animals. Chapter 1.1.5. http://www.oie.int/eng/normes/fmanual/A\_00014.htm
- Perelberg, A: Smirnov, M; Hutoran, M; Diamant, A; Bejerano, Y; Kotler, M. 2003. Epidemiological description of a new viral disease afflicting cultured *Cyprinus carpio* in Israel. *Israeli J. Aquat. – Bamidgeh.* 55: 5-12.
- Ronen, A; Perelberg, A; Abramowitz, J; Hutoran, M; Tinman, S: Bejerano, I; Steinitz, M: Kotler, M. 2003. Efficient vaccine against the virus causing a lethal disease in cultured *Cyprinus carpio*. *Vaccine* 21: 4677-4684.

- Tu, C; Weng, M-C; Shiau, J-R; Lin, S-Y. 2004. Detection of koi herpesvirus in koi *Cyprinus carpio* in Taiwan. *Fish Pathol*. 39: 109-110.
- Way, K; LeDeuff, R-M; Stone, DM; Denham, KL; St-Hilaire, S. 2004. Koi herpesvirus: Diagnostics and research at CEFAS Weymouth laboratory 2000-2003. International Koi Herpesvirus Workshop, London, 12-13 February 2004. http://www.frmltd.com/Workshop\_KHV.htm

# **Figures and Figure Legends**



**Figure 1. Examples of carp at the early stages of infection with KHV.** A: Common carp with no marked signs of disease apart from a small degree of fin rot and slight redness of abdomen. B: Koi carp with skin haemorrhages, congested fin and sunken eye, diagnosed positive for KHV by PCR.

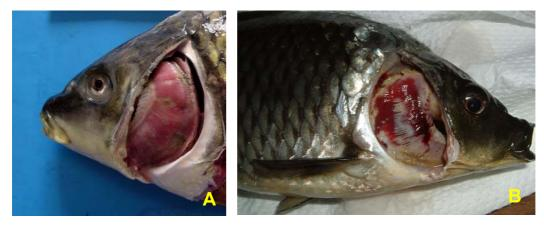

**Figure 2. Examples of common carp showing severe signs of KHV infection.** A: Fish from an outbreak in Japan, demonstrating pale and necrotic gills, and sunken eye; B: Fish from an outbreak in West Java, demonstrating severely necrotic gills with possible secondary bacterial infection.

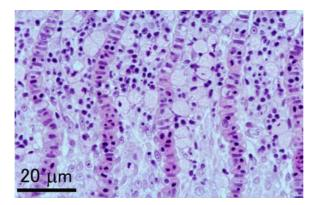

Figure 3. Section of gill tissue from KHV-infected carp. Note the hyperplasia and fusion of secondary lamellae.

# Experts outside the region

Expert	Laboratory
Prof. Ronald P. HEDRICK	Department of Medicine and Epidemiology
	School of Veterinary Medicine
	University of California
	Davis CA 95616
	USA
	E-mail: rphedrick@ucdavis.edu
Dr. Barry J. HILL	The Centre for Environment, Fisheries & Aquaculture
	Science (CEFAS)
	Barrack Road, The Nothe,
	Weymouth, Dorset DT4 8UB
	UNITED KINGDOM
	E-mail: <u>bjhill@cefas.co.uk</u>
Dr. Moshe KOTLER	Department of Pathology
	The Hebrew University-Hadassah Medical School
	Jerusalem 91120
	ISRAEL
	E-mail: mkotler@cc.huji.ac.il

# Experts in the region

Expert	Laboratory
Dr. Motohiko SANO	Diagnosis and Training Center
	Aquatic Animal Health Division
	National Research Institute of Aquaculture
	224-1 Hiruta, Tamaki, Mie 519-0423
	JAPAN
	E-mail: sanogen@fra.affrc.go.jp
Dr Mark Crane	AAHL Fish Diseases Laboratory
	Australian Animal Health Laboratory
	CSIRO Livestock Industries
	Private Bag 24
	Geelong Vic 3220
	AUSTRALIA
	E-mail: Mark.crane@csiro.au
Prof. Kishio Hatai	Division of Fish Disease
	Nippon Veterinary and Animal Science University, 1-
	7-1 Kyonan-cho
	Musashino, Tokyo 180
	JAPAN
	E-mail: <u>hatai@scan-net.ne.jp</u>
Mr. Agus Sunarto	Fish Health Research Laboratory
	Central Research Institute of Aquaculture
	Ministry of Marine Affairs and Fisheries
	Jakarta
	INDONESIA
	E-mail: agussunarto@hotmail.com